Unusual presentation of more common disease/injury

Bilateral pneumothoraces and pulmonary oedema following tracheostomy induced by acute tracheal obstruction

Deepak Kumar,¹ Brendan O'Hare,² Conard Timon,³ M Mukhtar,² Dermot Kelly²

¹Department of Anaesthesia, Mater Misericordiae University Hospital, Dublin, Ireland

²Department of Anaesthesia and Intensive Care, Royal Victoria Eye and Ear Hospital, Dublin, Ireland ³Department of Otolaryngology, Royal Victoria Eye and Ear Hospital, Dublin, Ireland

Correspondence to Dr Deepak Kumar, drkumar22@gmail.com

Summary

We describe the presentation of bilateral pneumothoraces with pulmonary oedema following an elective tracheostomy. A 69-year-old man underwent panendoscopy following primary chemoradiotherapy for locally invasive vocal cord carcinoma. A tracheostomy was performed for upper airway oedema and necrosis. Postoperatively, acute airway obstruction with profound desaturation developed. Tracheostomy tube suctioning dislodged an airway clot with clinical improvement and restoration of bilateral breath sounds. A chest X-ray subsequently demonstrated bilateral pneumothoraces with marked pulmonary oedema. Management, including chest drain insertion, resulted in stabilisation and subsequent full recovery. This case highlights the potential for more than one cause of life-threatening complication following tracheostomy. The importance of considering multiple pathologies in the setting of severe hypoxia and to institute prompt management is emphasised.

BACKGROUND

Complications following tracheostomy are uncommon and generally controllable; however, some can be fatal.¹ Pneumothorax is a rare but expected complication of the procedure.² Hydrostatic pulmonary oedema can occur after upper airway obstruction, but has not been reported following tracheostomy. This case describes the simultaneous development of bilateral pneumothoraces and pulmonary oedema following tracheostomy.

CASE PRESENTATION

A 69-year-old man was scheduled for panendoscopy following chemoradiotherapy for a locally invasive (T3N0M0) vocal cord squamous cell carcinoma. History was notable for hypertension and chronic obstructive pulmonary disease. He was an ex-smoker with a 40-pack year's history. Examination revealed stridor but was otherwise normal.

A preoperative chest x-ray (CXR) demonstrated emphysematous lung but was otherwise normal. Significantly a CT of the thorax revealed no evidence of a pulmonary bleb. Cardiac echocardiogram was normal (left ventricle ejection fraction>56%). MRI of the larynx showed glottic carcinoma extending into the anterior commissure and lower supraglottic space. A fibreoptic endoscopy examination under topical anaesthesia showed glottic oedema.

In the operating room, routine monitors were applied and the airway was secured with a 6 mm cuffed microlaryngoscopy tube following an uneventful awake fibreoptic intubation. Anaesthesia was then induced with propofol, remifentanil and mivacurium and maintained with oxygen, air, sevofurane and remifentanil. Microlaryngocopy revealed necrosis and oedema in the glottic and supraglottic regions. Multiple biopsies were taken. In view of these findings, an uneventful tracheostomy was performed with an 8 mm cuffed Shiley tracheostomy tube. At the end of the procedure, the patient was awake, breathing comfortably and haemodynamically stable.

An hour later, respiratory difficulty progressing to acute obstructive apnoea with profound desaturation (SaO₂ <80%) developed. Tracheostomy tube suctioning dislodged an airway clot with prompt improvement in gas exchange and oxygen saturation (figure 1). Auscultation of the chest revealed diminished breath sounds bilaterally with bilateral basal crackles. Despite 100% oxygen, respiratory distress continued with increasing tachypnoea and SaO₂ ranging between 90 and 93%.

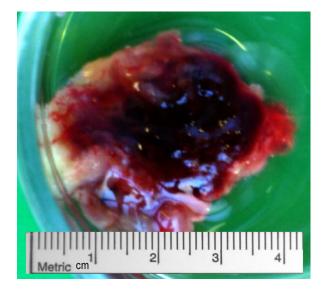

Figure 1 Haemorrhagic mucus plug, which was removed while changing tracheostomy tube. Histopathology was consistent with inflamed inspissated secretions.

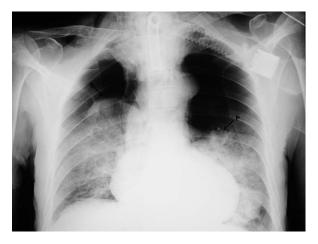

Figure 2 Bilateral pneumothoraces with lung collapse and pulmonary oedema.

CXR revealed bilateral pneumothoraces, subcutaneous emphysema and bilateral pulmonary infiltrates consistent with pulmonary oedema (figure 2). A left chest drain was inserted with immediate improvement in respiratory effort and oxygen saturation (>90%). Treatment with oxygen, diuretics, bronchodilators and chest physiotherapy resulted in gradual resolution of both pneumothoraces. This was confirmed by CXR (figure 3). The chest drain was removed on day 2 and the patient was discharged on day 10.

DISCUSSION

Tracheostomy is one of the oldest surgical procedures dating back to 3000 years. A Greek physician, Asklepiades is credited with undertaking a tracheostomy in 100 BC.³ Today, the complication rate ranges between 4% and 40% depending on the study design,^{1 2 4} and may relate to the procedure itself or to the equipment used. The commonest early complication is haemorrhage (3–6% of cases); others include tube displacement or obstruction, infection, pneumomediastinum and pneumothorax.^{1 2 4 5}

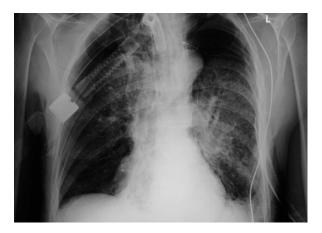

Figure 3 Chest x-ray following left chest drain insertion showing partial re-expansion of the lung on that side. The right-sided pnemothorax was resolved. Bilateral pulmonary oedema is evident.

The incidence of subcutaneous emphysema and pneumothorax is less than 1% following tracheostomy, but it carries significant morbidity and mortality.² ⁴ The mechanism usually involves damage to the tissues around the stoma with consequent entrainment of air.⁶

In the setting of upper airway obstruction, powerful inspiratory effort generates a marked negative intrathoracic pressure. This pressure 'sucks' air from the atmosphere into the mediastinum through the edges of the tracheostomy wound, or (in this case) possibly through the laryngeal biopsy sites. Air accumulates in the mediastinum, when this air reaches a sufficient pressure it ruptures through the pleura.⁷ The resulting pneumothorax leads to hypoxaemia by reducing alveolar ventilation following collapse of the lung. Prevention of the problem requires avoidance of airway obstruction and meticulous surgical technique, including limiting the time interval between dividing the cervical fascia and inserting the tracheostomy tube.⁷

Other less common causes of a pneumothorax in this setting include rupture of a pulmonary bleb, barotrauma or an iatrogenic problem (lung biopsy, central vein cannulation, etc).⁸ The possibility of pulmonary bleb rupture is remote in this case, given the absence of a pre-existing bleb on the preoperative CXR or CT of the thorax.

The pathogenesis of negative pressure pulmonary oedema is multifactorial and well described.^{9 10} It occurs with forced inspiration against a closed or obstructed airway. The mechanism appears to be transmission of negative intrapleural pressure to the pulmonary capillary bed leading to transudation of fluid from the pulmonary capillaries into the interstitial space. This results in the clinical picture of interstitial and alveolar oedema with impairment of gas exchange.¹¹

Our patient developed airway obstruction due to mucus plug formation in the tracheostomy tube. The consequent marked negative intrathoracic pressure resulted in interstitial oedema. This negative pressure also entrained air around the stoma and/or laryngeal biopsy sites, causing air to enter the mediastinum and subsequently rupture into the intrapleural space resulting in bilateral pneumothoraces. These dual pathologies led to severe hypoxaemia by different mechanisms—pulmonary oedema impairing gas exchange and bilateral pneumothoraces reducing alveolar ventilation. Both the pneumothorax and the interstitial oedema required prompt therapy in the post-anaesthesia care unit (PACU) to stabilise the patient.

In summary, better understanding of the potential causes of hypoxia following tracheostomy along with optimal surgical practice and heightened vigilance may help prevent such occurrences with their potentially fatal consequences.

Learning points

Better understanding of the potential causes of hypoxia following tracheostomy along with optimal surgical practice and heightened vigilance may help prevent such occurrences with their potentially fatal consequences.

Competing interests None.

BMJ Case Reports

Patient consent Obtained.

Correction notice This article has been corrected since it was published online on the 20 August 2012. The author list has been amended.

REFERENCES

- Durbin CG Jr. Early complication of tracheostomy. *Respir Care* 2005;50:511–15.
- Goldenberg D, Ari EG, Golz A, et al. Tracheostomy complication: a retrospective study of 1130 cases. Otolaryngol Neck Surg 2000;123:495–500.
- Szmuk P, Ezri T, Evron S, et al. A brief history of tracheostomy and tracheal intubation, from the bronze age to the space age. Intensive Care Med 2008;34:222–8.
- Silvester W, Goldsmith D, Uchino S, et al. Percutaneous versus surgical tracheostomy: a randomized controlled study with long-term follow up. Crit Care Med 2006;34:2145–52.
- Leyn PD, Bedert L, Delcrix M, et al. Tracheostomy: clinical review and guidelines. Eur J Cardiothoracic Surg 2007;32:412–21.

- Kremer B, Botos kremer AI, Eckel HE, et al. Indication, complication, and surgical techniques for pediatric tracheostomies—an update. J Pediatr Surg 2002;37:1556–62.
- Ameye F, Mattelin W, Ingels K, et al. Bilateral pneumothorax after emergency tracheotomy: case reports and a review of the literature. J Laryngol Otol 1994;108:69–70.
- 8. Baumann M, Noppen M. Pneumothorax. Respirology 2004;9:157-4.
- Scarbrough FE, Wittenberg JM, Smith BR, et al. Pulmonary edema following postoperative laryngospasm: case reports and review of the literature. J Am Dent Soc Anesthesiol 1997;44:110–16.
- Lorch DG, Sahn SA. Post-extubation pulmonary edema following anesthesia induced by upper airway obstruction. Are certain patients at increased risk? *Chest* 1986;90:802–5.
- Scott A, Lang MD, Peter G, et al. Review articles: pulmonary oedema associated with airway obstruction. Can J Anaesth 1990;37:210–18.

Copyright 2012 BMJ Publishing Group. All rights reserved. For permission to reuse any of this content visit http://group.bmj.com/group/rights-licensing/permissions. BMJ Case Report Fellows may re-use this article for personal use and teaching without any further permission.

Please cite this article as follows (you will need to access the article online to obtain the date of publication).

Kumar D, O'Hare B, Timon C, Mukhtar M, Kelly D. Bilateral pneumothoraces and pulmonary oedema following tracheostomy induced by acute tracheal obstruction.

BMJ Case Reports 2012;10.1136/bcr-2012-006557, Published XXX

- Become a Fellow of BMJ Case Reports today and you can:
- Submit as many cases as you like
- ► Enjoy fast sympathetic peer review and rapid publication of accepted articles
- Access all the published articles

► Re-use any of the published material for personal use and teaching without further permission

For information on Institutional Fellowships contact consortiasales@bmjgroup.com

Visit casereports.bmj.com for more articles like this and to become a Fellow